



Laser Resection of a Peripheral Giant Cell Granuloma in a 12 Year Old Boy: A Case Report

Samia Aboujaoude ^a, Roula Dib Khalaf ^a, Carla Moukarzel ^a
and Georges Aoun ^{b*}

^a Pediatric Dentistry and Public Dental Health, Lebanese University, Beirut, Lebanon.

^b Oral Medicine and Maxillofacial Radiology, Lebanese University, Beirut, Lebanon.

Authors' contributions

This work was carried out in collaboration among all authors. All authors read and approved the final manuscript.

Article Information

DOI: 10.9734/JAMMR/2023/v35i175097

Open Peer Review History:

This journal follows the Advanced Open Peer Review policy. Identity of the Reviewers, Editor(s) and additional Reviewers, peer review comments, different versions of the manuscript, comments of the editors, etc are available here: <https://www.sdiarticle5.com/review-history/101962>

Case Report

Received: 17/04/2023

Accepted: 19/06/2023

Published: 28/06/2023

ABSTRACT

Peripheral giant cell granuloma is the most common non-neoplastic lesion that arises from the gingiva or alveolar mucosa. Although its etiology remains unclear, it is believed to be a reactive gingival overgrowth in response to local irritation, chronic trauma, or hormonal imbalance. In this report, we discuss the case of a 12-year-old male patient who presented with complaint of chewing difficulties due to gingival growth. The diagnosis of peripheral giant cell granuloma was made based on clinical and histopathological examinations. The lesion was removed with a diode laser in a chairside procedure.

Keywords: Peripheral giant cell granuloma; diode laser; gingival growth.

*Corresponding author: E-mail: dr.georgesoun@gmail.com;

1. INTRODUCTION

Peripheral giant cell granuloma (PGCG), also called giant cell epulis, giant cell hyperplasia, peripheral giant cell reparative granuloma, or peripheral giant cell tumor, is the most common non-neoplastic lesion that arises exclusively from the gingiva or alveolar mucosa [1, 2]. Although its etiology remains unclear, it is believed to be a reactive gingival overgrowth in response to local irritation, chronic trauma, or hormonal imbalance [1]. PGCG usually originates from the periosteum's connective tissue or periodontal membrane and presents as a soft extra-osseous tissue, purplish-red nodule, which is often painless, lobular, and ulcerated [3]. Occasionally, the lesion may progress and reach a significant size that compromises normal oral functions [4].

The mandibular region is the most common site for PGCG development, which typically affects individuals between 50 and 60 years of age, with a female predilection [5]. PGCG can be a solitary expression of hyperparathyroidism or associated with a subclinical group called hypophosphatemic rickets [6,7]. The main differential diagnosis of PGCG includes parulis, pyogenic granuloma, peripheral odontogenic fibroma, and peripheral ossifying fibroma [8].

A variety of treatment modalities have been suggested for PGCG, with surgical resection being the most utilized and laser-assisted excision being a less frequently employed approach [9,10].

In this report, we present a case of PGCG in a 12-year-old boy and describe the use of diode laser treatment as an alternative modality.

2. CASE REPORT

A 12-year-old male patient and his parents presented to the Department of Pediatric Dentistry at the Faculty of Dental Medicine, Lebanese University, with a complaint of chewing difficulties due to gingival growth. The patient was physically healthy with no notable extra-oral findings. The lesion had started as a small swelling a month earlier, and the patient's dentist, who misdiagnosed it as an abscess, extracted the primary upper left canine without noticeable results.

Intraoral examination revealed poor oral hygiene and a large, pedunculated, non-hemorrhagic, reddish-blue mass with regular contours originating from the periodontal ligament. The

lesion, elastic on palpation, was located on the palate, involving the maxillary permanent left incisors and the erupting permanent left canine (Fig. 1).



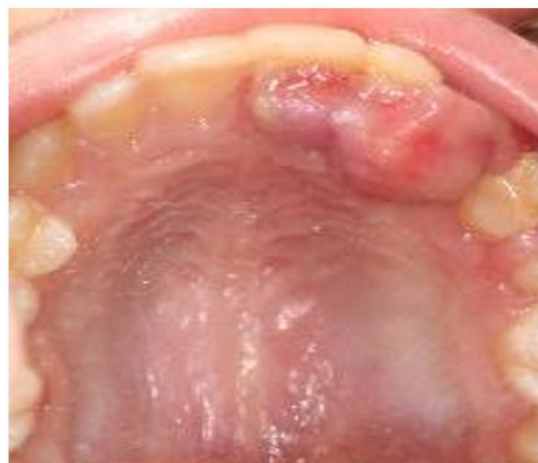

Fig. 1. Intraoral photograph showing a non-hemorrhagic, reddish-blue pedunculated lesion on the palate, extending from the maxillary permanent left incisors to the erupting permanent left canine

Radiological examination showed superficial interproximal bone resorption and widening of the periodontal ligament space without alteration of the alveolar ridge (Fig. 2).



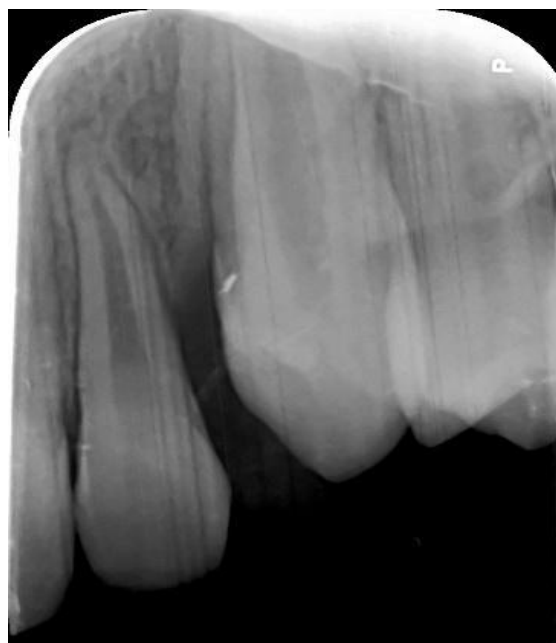

Fig. 2. Periapical x-ray showing superficial bone resorption and widening of the periodontal ligament between the permanent upper left lateral and canine

The patient's parents were informed about the suggested treatment, and consent was signed. Local anesthesia was applied, and the overgrowth mass was completely excised down to the periosteum with a diode laser (Fig. 3), followed by a cautious curettage of the lateral incisor root. The diode laser (Picasso Lite, AMD laser, West Jordan, UT) of 3.0 watts and 810 nm of wavelength was set on continuous mode, and the beam light was delivered by a pen-style handpiece and fiber tip.



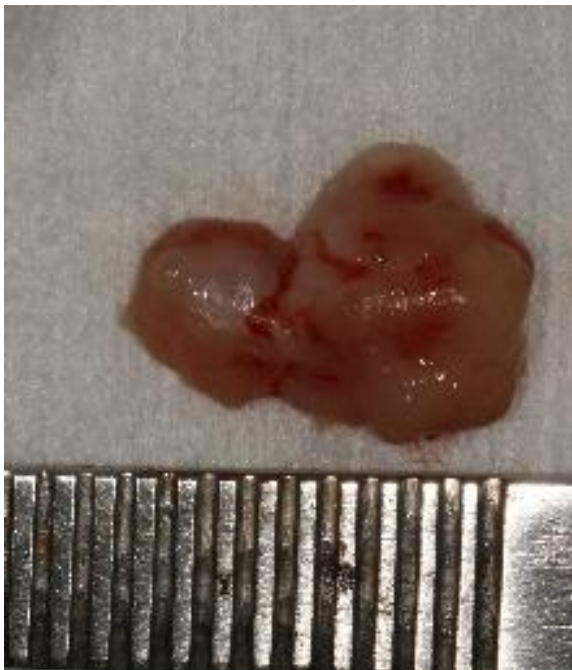

Fig. 3. Gingival tissue enlargement totally removed by laser diode

The excised specimen (1 x 0.5cm) was sent for histopathologic examination, which revealed a tumor proliferation composed of fusiform cells with ovoid to spindle-shaped nuclei associated with multinucleated giant cells and foci of ossification. The surface appeared to have a focally eroded stratified squamous epithelium exposing elaborated granulation tissue. Histologically, the excisional specimen was compatible with a PGCG of the oral cavity (Fig. 5).

To prevent post-procedural infections, prophylactic antibiotherapy (Ospamox® 250 mg/5 ml, 25 mg/kg/day) for seven days was prescribed to the patient. Additionally, he was advised to maintain proper oral hygiene and to rinse with chlorhexidine gluconate 0.12%

(GUM, Paroex®) three times a day for a week, starting the day after. A follow-up examination after 14 days showed complete healing (Fig. 6).

Hemostasis and decontamination of the exposed area by the laser were completed without the need for stitches (Figs. 4a and 4b).



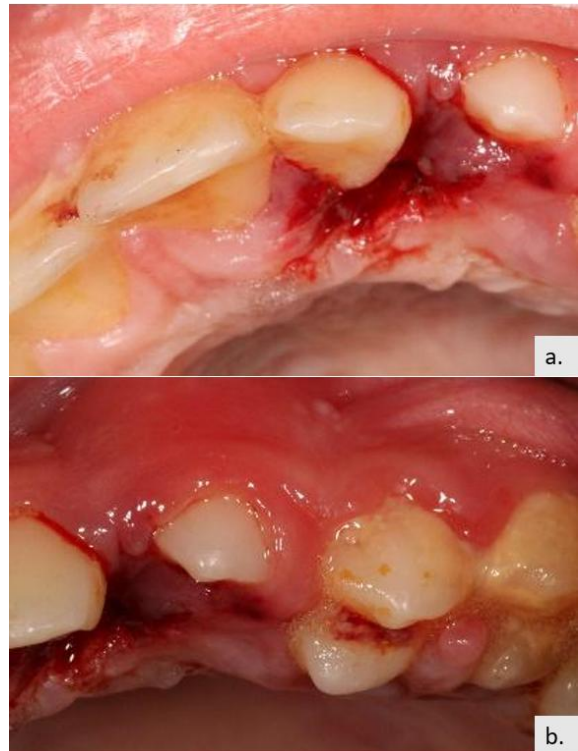

Fig. 4. a. Palatal view after resection of the lesion by diode laser; b. Buccal view after resection of the lesion by diode laser

3. DISCUSSION

PGCG is a rare, non-neoplastic, reactive hyperplastic lesion of the oral cavity that arises from the gingival mucosa and is generally painless and reddish-purple in appearance [11]. The etiology of PGCG is believed to be related to factors such as calculus, food materials, and overhanging restorations [11]. Histologically, PGCG is characterized by the presence of multinucleated giant cells in a prominent stroma. The lesion is commonly seen in the mandible, with a significant female predilection. PGCG usually appears between the second and fifth decades, but cases have been reported in children as well [12-15]. In the present case, the patient was below the common range average at 12 years old.

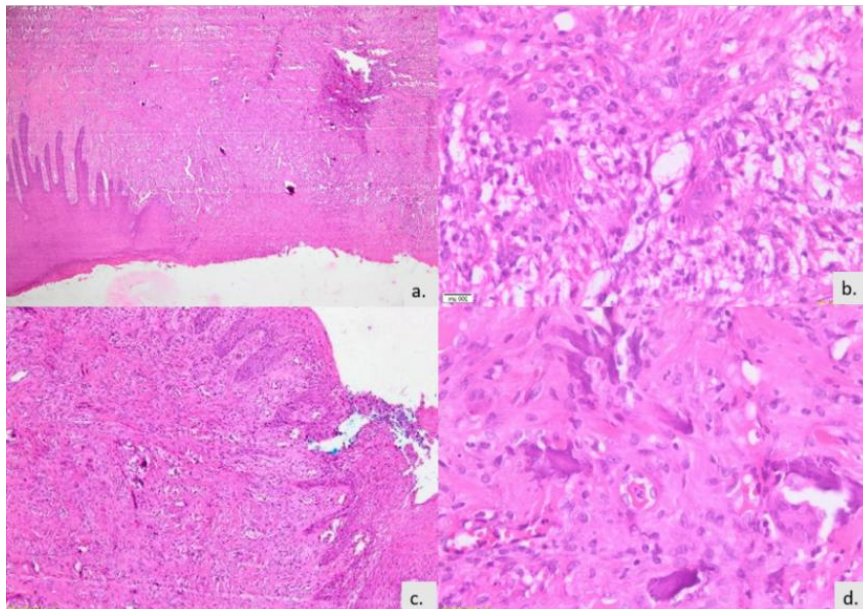

Fig. 5. a. eroded epithelium; b. multinucleated giant cells; c. bundles of spindle cells; d. foci of ossification



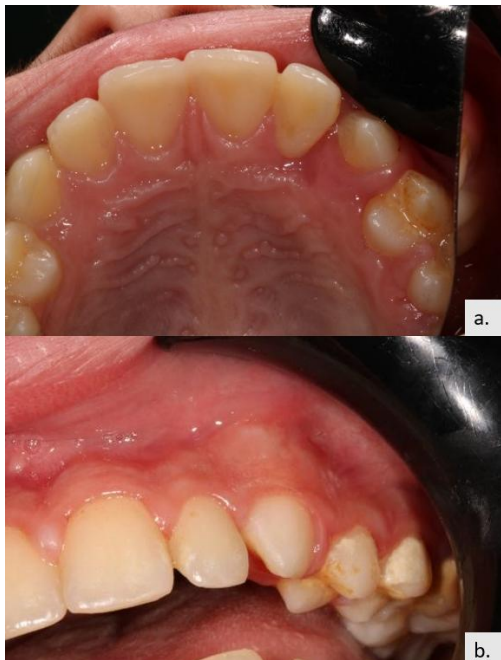

Fig. 6. a. 14-day post-operative palatal view; b. 14-day post-operative buccal view

Pyogenic granuloma, peripheral ossifying fibroma, and peripheral odontogenic fibroma can all present clinically in a manner similar to PGCG and must be differentiated based on histopathologic examination confirming the oral mucosal origin of the giant cells [16]. Radiographs are an important diagnostic tool to confirm and prevent potential complications, such as bone or tooth loss/movement adjacent to

the lesion. In the present case, superficial interproximal bone resorption and widening of the periodontal ligament space were observed, but the para-apical radiography excluded the presence of any central bony lesion with cortical perforation.

Various treatment modalities for PGCG have been described, including ethanolamine oleate sclerotherapy, surgical resection, and laser excision [10,17,18]. Using diode lasers can decrease chair time, accelerate patient healing, reduce post-operative pain, and decrease the risk of infections due to the low potency of the laser [17,19]. Extensive removal of the entire base of the lesion by diode laser and appropriate curettage can help reduce the risk of multiple recurrences.

4. CONCLUSION

Early detection of PGCG permits the use of conservative surgical methods with a lower risk of infection, such as laser resection. This approach minimizes the operative time and reduces post-operative pain. Moreover, early diagnosis of PGCG may prevent the progression of the lesion, leading to irrational tooth extraction.

CONSENT

The patient's parents gave their approval and written consent to report his images and other clinical information relating to his case in a medical publication.

ETHICAL APPROVAL

As per international standard or university standard written ethical approval has been collected and preserved by the author(s).

COMPETING INTERESTS

Authors have declared that no competing interests exist.

REFERENCES

1. Neville BW, Damm DD, Allen CM, Chi AC. Oral and Maxillofacial Pathology. 4th ed. St. Louis: Elsevier; 2016.
2. Katsikeris N, Kakarantza-Angelopoulou E, Angelopoulos AP. Peripheral giant cell granuloma. Clinicopathologic study of 224 new cases and review of 956 reported cases. Int J Oral Maxillofac Surg. 1988;17(2):94-99.
3. Chaparro-Avendaño AV, Berini-Aytés L, Gay-Escoda C. Peripheral giant cell granuloma. A report of five cases and review of the literature. Med Oral Patol Oral Cir Bucal. 2005;10(1):53-7;48-52.
4. Flaitz CM. Peripheral giant cell granuloma: a potentially aggressive lesion in children. Pediatr Dent. 2000;22(3):232-233.
5. Zhang W, Chen Y, An Z, Geng N, Bao D. Reactive gingival lesions: a retrospective study of 2,439 cases. Quintessence Int. 2007;38(2):103-110.
6. Neville BW, Damm DD, Allen CM, Bouquot JE, editors. Soft tissue tumors. In: Oral and Maxillofacial Pathology. 3^d ed. St. Louis: Saunders. 2009:507-563.
7. Giansanti JS, Waldron CA. Peripheral giant cell granuloma: review of 720 cases. J Oral Surg. 1969;27(10):787-791.
8. Nekouei A, Eshghi A, Jafarnejadi P, Enshaei Z. A review and report of peripheral giant cell granuloma in a 4-year-old child. Case Rep Dent. 2016; 2016:7536304.
9. Pulicari F, Pellegrini M, Porrini M, Kuhn E, Spadari F. Peripheral giant cell granuloma, diode laser surgical treatment: a case report. J Surgery. 2022;2(2):1044.
10. Sotoode SM, Azimi S, Taheri SA, Asnaashari M, Khalighi H, Rahmani S, et al. Diode laser in minor oral surgery: a case series of laser removal of different benign exophytic lesions. J Lasers Med Sci. 2015;6(3):133-138.
11. Andersen L, Fejerskov O, Philipsen HP. Oral giant cell granulomas. A clinical and histological study of 129 new cases. Acta Pathol Microbiol Scand A. 1973;81(5):606-616.
12. Scandina Soames JV, Southam JC. Hyperplastic, neoplastic and related disorders of oral mucosa. In: Soames JV. ed. Textbook of Oral Pathology. 4th ed. Oxford, UK: Oxford Medical Publications. 2000:103.
13. Jindal DG, Kushwaha SS, Joshi S, Sepolia N, Jindal V, Jain K. Peripheral giant cell granuloma: a case report with review on its histogenesis and recurrence. Dent J Adv Stud. 2019;7(02):95-98.
14. Grand E, Burgener E, Samson J, Lombardi T. Post-traumatic development of a peripheral giant cell granuloma in a child. Dent Traumatol. 2008;24(1):124-126.
15. Shadman N, Ebrahimi SF, Jafari S, Eslami M. Peripheral giant cell granuloma: a review of 123 cases. Dent Res J (Isfahan). 2009;6(1):47-50.
16. Aoun G. Pyogenic granuloma of the oral cavity: clinical and histopathological features, etiopathogenesis, and management. J Health Sci Res. 2023;8(1):26-28.
17. Patil KP, Kalel KP, Kanakdande VD. Peripheral giant cell granuloma: a comprehensive review of an ambiguous lesion. J Int Clin Dent Res Organ. 2014;6(02):118-125.
18. Said Ahmed W. Efficacy of ethanolamine oleate sclerotherapy in treatment of peripheral giant cell granuloma. J Oral Maxillofac Surg. 2016;74(11):2200-2206.
19. Fornaini C, Rocca JP, Merigo E. 450 nm diode laser: A new help in oral surgery. World J Clin Cases. 2016;4(9):253-257.

© 2023 Aboujaoude et al.; This is an Open Access article distributed under the terms of the Creative Commons Attribution License (<http://creativecommons.org/licenses/by/4.0>), which permits unrestricted use, distribution, and reproduction in any medium, provided the original work is properly cited.

Peer-review history:

The peer review history for this paper can be accessed here:
<https://www.sdiarticle5.com/review-history/101962>