

Journal of Cancer and Tumor International

12(4): 73-80, 2022; Article no.JCTI.94708

ISSN: 2454-7360

Histopathological Characteristics of Breast Lesions in a Tertiary Health Institution in Southwest Nigeria: A 9-year Review

Olabisi Ayo-Aderibigbe ^a, Taiwo Oloyede ^b, Adebayo Adekunle ^a, Oluwole Odujoko ^a, Taiwo Babatunde ^a, Samson Ojedokun ^c and Afolabi Salawu ^{c*}

Authors' contributions

This work was carried out in collaboration among all authors. All authors read and approved the final manuscript.

Article Information

DOI: 10.9734/JCTI/2022/v12i4222

Open Peer Review History:

This journal follows the Advanced Open Peer Review policy. Identity of the Reviewers, Editor(s) and additional Reviewers, peer review comments, different versions of the manuscript, comments of the editors, etc are available here:

https://www.sdiarticle5.com/review-history/94708

Review Article

Received 11 October 2022 Accepted 16 December 2022 Published 20 December 2022

ABSTRACT

Background: The breast is affected by several diseases, including developmental, inflammatory, and neoplastic. While benign breast neoplasms are usually more common, breast cancer is the most common nonskin cancer and the leading cause of cancer-related deaths in women after lung cancer in the world.

Objective: The review aimed to assess the histopathological diagnosis of breast lesions over a period of 9years

Methods: This was a retrospective review of eight hundred and fourteen histopathologic cases of breast lesions accessed through laboratory records of all breast lesions cases seen. The demographic data were obtained and the patient's histology slides were reviewed. The tumors were classified according to the WHO International Classification of breast tumors and Malignant breast tumors were graded according to the Nottingham grading system. Data were analyzed using SPSS version 25.

Results: The majority of breast cancer cases were seen in patients below 40 years, malignant cases were predominant in older age groups (40 – 59 years; 57.4%, 60 years and above; 23.3%)

^a Department of Morbid Anatomy and Histopathology LAUTECH Teaching Hospital Ogbomoso, Oyo State, Nigeria.

^b Department of Chemical Pathology, Federal Teaching Hospital Kastina, Kastina State, Nigeria.
^c Department of Chemical Pathology, LAUTECH Teaching Hospital Ogbomoso, Oyo State, Nigeria.

^{*}Corresponding author: Email: salawu.afolabi@yahoo.com;

and malignancy was significantly associated with age group, p-value < 0.05. The prevailing neoplasm was Benign type (68.3%) while malignant neoplasm accounted for 30.2% and invasive ductal carcinoma (89.1%) was most prevalent. Moreso, the majority were in grade 2; 152 (76.8%) using the Nottigham grading system. However, the commonest benign neoplasm was fibroadenoma (53.7%) followed by fibrocystic change (20.1%).

Conclusion: Breast lesions are common in this environment. Benign breast neoplasms are more commoner than malignant diseases. One in three of every sub-Saharan woman diagnosed with malignant breast lesion may not survive five years post-diagnosis. The prognosis of breast malignancies in sub-Saharan is poor due to late Presentation, ignorance, and poverty.

Keywords: breast lesion; histopathology; Ogbomoso; Nigeria.

1. INTRODUCTION

Breast cancer is the most common cancer type in women in sub-Saharan Africa, affecting 129,000 women who were newly diagnosed in 2020. In high-income countries, breast cancer has a good prognosis, but in sub-Saharan Africa, survival is considerably lower. In this region, estimates for 5-year survival are near 50%, which implies that 1 in 2 women diagnosed with the disease has died within 5 years after diagnosis, compared with fractions in the USA of 1 in 5 for Black women and 1 in 10 for White women [1].

The annual number of women diagnosed with breast cancer in sub-Saharan Africa is projected to nearly double by 2040, due to population aging and expansion. This increase will even be larger if lifestyle and fertility changes are factored in. Although not fully understood, changing demography (increasing older population). socioeconomic conditions improving consequent westernization of lifestyles, delayed childbearing age, low parity, increasing breast health awareness, improving diagnostic capacity, and reporting have been proposed as the rationale for the rising incidence of breast cancer in Nigeria [2]. Breast cancer is thus rightfully considered a public health problem with several screening modalities to detect early breast cancer [2].

Pain, palpable lump, nipple discharge, or lumpiness, singly or in combination represent the common presentation of breast diseases, while self or clinically detected mass is the most common presentation of breast cancer [1–3]. Hence, a breast lump in a female of any age causes significant anxiety, warranting hospital visits to confirm or exclude breast cancer.

This study reviews the demographic and histopathological characteristics of breast lesions

seen at a pathology laboratory of a district hospital in South West Nigeria and compares the findings with similar studies in Nigeria and elsewhere [2–4].

2. METHODS

2.1 Study Area

The study was carried out at the department of Morbid Anatomy and Histopathology, Ladoke Akintola University Teaching Hospital located in Ogbomoso North Local Government Oyo State Nigeria. This tertiary health serves Ogbomoso, Oyo town, Oke-Ogun, and the environs.

2.2 Study Design

This was a retrospective review of histopathologic cases of breast lesions diagnosed at the histopathology department.

2.3 Duration of Review

The review was done over a 9-year period, from January 2012 to December 2021.

2.4 Procedure

Request forms and duplicate copies of all histologically diagnosed breast lesions during the period were retrieved. demographic and histopathologic data were collated. The corresponding slides were then retrieved and reviewed. However, where such slides were missing or faded, new slides were made from formalin-fixed, paraffin-embedded blocks. Where the above data or slides or blocks could not be found, those were excluded from the study. The tumors were classified according to the World Health Organization International Classification of breast tumors [5]. Malignant breast tumors were graded according to the Nottingham grading system [6].

2.5 Data Analysis

All data were computed and analyzed using SPSS version 25. Continuous variables were summarized using range and mean ± standard deviation, while categorical variables presented as percentage frequencies were determined using descriptive statistics. Data were displayed using tables and charts.

3. RESULTS

A total number of 814 breast samples were received in the histology department of LAUTECH Teaching Hospital Ogbomoso.

Table 1 twenty-two (2.7%) of the diagnosed patients were male and seven hundred and ninety-two (792: 97.3%) were female and the majority of patients were below 40 years (Male; 72.7%, Female; 58.6%) with most predominant between the ages of 20-39years of age (15:68.2%) in male and 382: 48.2% in female) and the mean age was 36.80 ± 15.7 years.

Table 2 the prevailing neoplasm was Benign type (68.3%) while malignant neoplasm accounted for 30.2% of the reviewed record data. Other nonneoplastic lesions were only 1.5% (Table 2).

Moreso, using the Nottigham grading system grade 1; 9 (4.5%), grade 2; 152 (76.8%), grade 3; 35 (17.7%), and grade 4; 2 (1%).

Histological diagnosis revealed that the predominant malignant breast disease was invasive ductal carcinoma (89.1%), and other forms of carcinoma were seen in a few percentages Fig. 1.

Table 3 the most frequently reported benign neoplasm was fibroadenoma 305(53.7%) followed by fibrocystic change 118(20.1%).

Table 4 the majority of breast cancer cases were seen in patients below 40 years, malignant cases were predominant in older age groups (40 - 59) years; 57.4%, 60 years and above; 23.3%) and malignancy was significantly associated with age group, p-value < 0.05.

Trend analysis across all age groups showed an increased number of breast cancer cases between 2012 and 2016, a dip between 2017 and 2018, and an upward trend between 2019 and 2021. About one-third (33.5%) of all breast tumor samples were malignant and malignancy increased from 26.3% in 2012 to 42.6% in 2021 (Fig. 2).

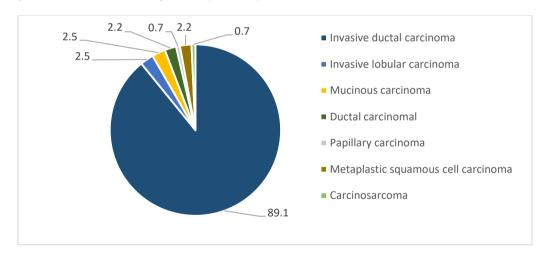

Fig. 1. Percentage distribution of malignant neoplasms

Table 1. Demographic profile of breast cancer patients

Age group	Male n (%)	Female n (%)	Total n (%)
< 20 years	1 (4.5)	82 (10.4)	83 (10.2)
20 – 39 years	15 (68.2)	382 (48.2)	397 (48.8)
40 – 59 years	4 (18.2)	245 (30.9)	249 (30.6)
60 years and above	2 (9.1)	83 (10.5)	85 (10.4)
Total	22 (2.7)	792 (97.3)	814
Mean age	32.82 ± 15.0	36.91 ± 15.7	36.80 ± 15.7

Table 2. Pathological characteristics of breast lesion

Characteristic	Frequency (%)
Nature of lesion	
Nonneoplastic lesion	12 (1.5)
Benign neoplasm	556 (68.3)
Malignant neoplasm	246 (30.2)
Grade nottigham	
1	9 (4.5)
2	152 (76.8)
3	35 (17.7)
4	2 (1)

Table 3. Frequency distribution of benign neoplasms

Histologic categories and specific subtypes	Frequency (%)	
Nonproliferative epithelial lesions		
Fibrocystic change	118 (20.1)	
Tubular adenoma	14 (2.5)	
Lactational adenoma	6 (1.1)	
Proliferative epithelial lesions without atypia		
Intraductal papilloma	8 (1.4)	
Sclerosing adenoma	8 (1.4)	
Flat epithelial hyperplasia	2 (0.4)	
Proliferative epithelial lesions with atypia		
Atypical ductal hyperplasia	8 (1.4)	
Fibroepithelial tumors		
Fibroadenoma	305 (53.7)	
Benign phyllodes tumor	16 (2.8)	
Mesenchymal tumors		
Lipoma	2 (0.4)	
Dermatofibroma	1 (0.2)	
Others		
Dermoid cysts	3 (0.5)	
Mastitis	6 (1.1)	
Fat necrosis	6 (1.1)	
Dermatofibroma	2 (0.4)	
Stromal fibrosis	6 (1.1)	
Neurofibroma	1 (0.2)	
Adenomyoepithelial adenosis	2 (0.4)	
Normal residual breast tissue	15 (2.6)	
Tumor of the male breast		
Gynaecomastia	19 (3.3)	
Total	568 (100)	

Table 4. Breast cancer category by age group of patients

Age group	Benign n (%)	Malignant n (%)	Y ² (p-value)
< 20 years	83 (15.5)	0 (0.0)	276.7 (*<0.0001)
20 – 39 years	342 (63.7)	52 (19.3)	
40 – 59 years	92 (17.1)	155 (57.4)	
60 years and above	20 (3.7)	63 (23.3)	

^{*} Y^2 : Chi-square statistic, p-value < 0.05 indicates significance

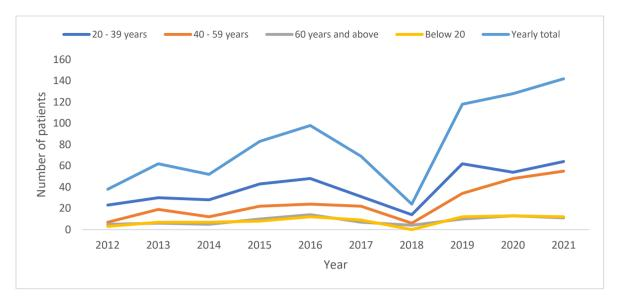

Fig. 2. Trend of breast cancer cases between 2012 and 2021

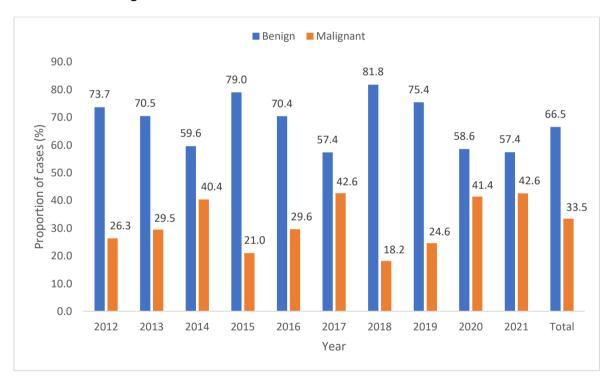

Fig. 3. Annual percentage of breast lesions

From Fig. 3, it was observed that benign lesions are more prevalent than malignant neoplasms without any regular or consistent pattern on yearly basis.

4. DISCUSSION

The investigation of breast lesions accounted for 11.5% of the workload in our Pathology unit. This proportion is higher than the 8.1%, 7.1%, and 3.5% reported by Eke et al. [7] in Makurdi, Isah

et al. [8] in Sokoto, and Yusufu et al. [9] in Zaria, respectively, but compares favorably with the 13% reported by Ezike et al. [2] Federal Capital Territory Abuja. Our figure is, however, lower than the 26% reported by Nwafor and Keshinro in Lagos [10].

Male breast lesions are relatively rare with male breast cancer (MBC), accounting for <0.02% of all cases [1,2,4]. This study recorded only 19 (3.3%) cases of breast diseases in males, with a

striking female-to-male ratio of 33:1.0. Our male affectation rate of 3.3% is congruent with reported rates of 2.0%-3.5% [9,11,12] within Nigeria but was higher than 1.4% reported by Eke et al in Abuja, and 1.3% reported by Ogbuanya et al. [13] However, our finding is consistent with most other series, [9,12] gynecomastia (100% n = 19) was the most common lesion seen in males in our study. It is noteworthy that Ibrahim et al. [14] in Kano, and Ogbuanya et al. [13] in Abakaliki, Nigeria, documented MBC as the most common breast disease in males. However, this was contrary to the findings in our study as all the breast lesions received over the period of study among males were all benign.

Fibroadenoma was the single most common entity (37.5%) and the most common BBN (53.7%) in this work. All other recent works [7,9,11] in Nigeria recorded fibroadenoma as the most frequent BBN except Jeje et al. [15] who reported fibrocystic change as the most common BBN. The documented percentage proportion of fibroadenoma in selected works across Nigeria ranges from 43.1% to 76.1%. [9,12,16] epithelial calcifications, papillary apocrine change, or cysts larger than 0.3 cm [2].

Fibrocystic change, an entity that comprises a group of non-proliferative morphologic changes, is the second most common BBN in our study like other recorded works [17,18] in Nigeria, but the report by Jeje et al. [15] highlighted above where it was the most common BBN. It could mimic carcinoma clinically and radiologically due to calcifications and inflammatory changes caused by some of its morphologic elements [2]. Other BBNs were relatively rare, individually or as a group in our review, with a frequency similar to other reports [16,18,19].

Comparative to the rate of 3.3% reported in Calabar [20] and 2.3% in Abakaliki, [13] it is noteworthy that proliferative lesions (intraductal papilloma, atypical ductal hyperplasia sclerosing adenosis, and flat epithelial hyperplasia) in this study comprised 2.1% of BBNs. These lesions are believed to carry a relative risk for developing invasive breast carcinoma of 1.5% to 2% [2,21]. As with studies across Nigeria.

Malignant breast neoplasm MBNs accounted for 30.2% of all breast diseases reported in this study. The reported proportions of breast carcinoma in Nigerian studies ranged from 21.3% to 44.3% [7,9,12,16,22]. The higher rates

reported by Nwafor and Udo. in Uvo (44.3%). [10] Odbuanya et al., in Abakaliki (43.7%), [13] and Eke et al., in Makurdi (43.6%) [7] are in the minority, and the reason is not immediately apparent. Irabor et al. [21] documented an unusually low proportion of 10.6%. This may be due to the design of their study which examined only breast lumps from an arm of their general surgery unit. The carcinomas affected women predominantly in the fifth decade of life at diagnosis. The index age distribution is in conformity with the majority of the documented works in Nigeria [23-25]. The peak age of incidence was reported a decade earlier in Makurdi [7] and a decade later in Sokoto [8]. Biologic, genetic, and possibly changing environmental factors may be responsible for the early onset of carcinogenic processes in our women [26].

Invasive ductal carcinoma (89.1%) was the prevalent histologic subtype of breast cancer in our study and this is consistent with previous works around the world [1,2,4,9]. The relatively less aggressive subtypes were fewer with invasive lobular and mucinous carcinoma being a distant second after invasive ductal carcinoma. Breast cancer grade is one of the Category I prognostic factors according to the College of American Pathologists which has demonstrated a reproducible significant correlation with patients' outcomes and utility in their clinical management [27].

Grade II cancers were the most common in this index study (76.8%). This finding mirrors the works of Ezike et al. [2] and Mandong et al. [17] who reported prevalent Grade II tumors. This finding, however, contrasts with the reported predominance of Grade III cancers by Gogo-Abite et al. [22] and Bewtra, [19] and the findings by Imam et al. [28] who reported Grade I tumors as the majority in their study.

From our observation, trend analysis across all age groups showed an increased number of breast cancer cases between 2012 and 2016, a dip between 2017 and 2018 with an upward trend between 2019 and 2021, and malignancy increased from 26.3% in 2012 to 42.6% in 2021. There were no plausible explanations for the trends, however, future trend analysis could be corroborated by these findings.

5. CONCLUSION

Breast lesions are common in this environment. Benign breast neoplasms are more commoner than malignant diseases. One in three of every sub-Saharan woman diagnosed with malignant breast lesion may not survive five years postdiagnosis. The prognosis of breast malignancies in sub-Saharan is poor due to late Presentation, ignorance, and poverty.

Therefore, public enlightenment should be intensified which would encourage early presentation. Government should subsidize treatment and improve the health sector.

CONSENT

It is not applicable.

ETHICAL APPROVAL

As per international standard or university standard written ethical approval has been collected and preserved by the author(s).

COMPETING INTERESTS

Authors have declared that no competing interests exist.

REFERENCES

- Azubuike SO, Muirhead C, Hayes L, 1. McNally R. Rising global burden of breast cancer: The case of sub-Saharan Africa emphasis (with on Nigeria) and implications for regional development: A review. World J Surg Oncol. 2018;16(1):1-13.
 - DOI:10.1186/S12957-018-1345-2/FIGURES/7
- Ezike KN, Raphael S, Okwudire-Ejeh IA, 2. Okonkwo DI. Breast lesions in a district hospital: Demographic and histopathologic characteristics. Annals Tropical of Pathology. 2020;11(2):113. DOI:10.4103/ATP.ATP_23_20
- 3. Kumar V, Abbas AK, Aster JC, Cotran RS, Robbins SL, Stanley L. Robbins & Cotran Pathologic Basis of Disease. 10th Ed.; 2015.
- Breast Anatomy & Function: Pregnancy, 4. Breastfeeding & Cancer. Available:https://www.emedicinehealth.co m/breast/article em.htm Access on November 23, 2022.
- 5. Tan PH, Ellis IO. Myoepithelial and epithelial-myoepithelial, mesenchymal and fibroepithelial breast lesions: Updates from the WHO classification of tumours of the

- breast 2012. J Clin Pathol. 2013:66(6):465-470.
- DOI: 10.1136/iclinpath-2012-201078
- 6. Nottingham Score for Breast Cancer | Available:https://www.oncolink.org/frequent ly-asked-questions/cancers/nottinghamscore-for-breast-cancer
 - Access on November 23, 2022.
- Eke BA, Ojo BA, Akaa PD, Ahachi CN, 7. Soo C, Adekwu A. The spectrum of breast diseases in nigeria north central: A histopathological survey. J Adv Med Pharm Sci. 2017;13(3):1-6. DOI: 10.9734/JAMPS/2017/32384
- 8. Rt I, Sm S, At M, Oo O, Om M. Analysis of female breast biopsies in Usmanu Danfodiyo University Teaching Hospital (UDUTH) Sokoto, Nigeria; A ten year retrospective study. IOSR Journal of Dental and Medical Sciences (IOSR-JDMS) e-ISSN, 8(4):55-58, Available:www.iosrjournals.orgwww.iosrjou rnals.org
 - Access on November 23, 2022.
- 9. Yusufu L, Odigie V, Mohammed A. Breast masses in Zaria, Nigeria. Ann Afr Med. 2004;2(1):13-16. Available:https://www.ajol.info/index.php/a am/article/view/8270 Access on November 23, 2022.
- 10. Nwafor C, Keshinro S. The pathology of breast biopsies in a sample of Nigerian patients: Review and analysis. Annals of African Surgery. 2015;12(2). DOI: 10.4314/aas.v12i2
- Ezeome 11. EB, Emegoakor CD. Chianakwana GU, Anyanwu S. The pattern of male breast cancer in Eastern Nigeria: A 12 year review. Nigerian Medical Journal. 2010;51(1).
 - DOI: 10.4314/nmj.v51i1.59861 Ahmed A, Ukwenya Y, Abdullahi A,
- 12. Muhammad I. Management and outcomes of male breast cancer in Zaria, Nigeria. Int J Breast Cancer, 2012;2012;1-6. DOI: 10.1155/2012/845143
- 13. Ugwu-Olisa OA, Nnamdi AS, Gregory NC, Festus I. Clinicopathologic study of breast lumps in Abakaliki, South Eastern Nigeria. Asian J Med Sci. 2016;7(3):58-64. DOI: 10.3126/AJMS.V7I3.13772
- Yusuf I, Atanda A, Umar A, et al. Cancer in Kano, Northwestern Nigeria: A 10-year update of the kano cancer registry. Undefined. Published online; 2017. DOI: 10.4103/ATP.ATP_12_17

- 15. Jeje EA, Mofikoya BO, Oku YE. Pattern of breast masses in Lagos: A private health facility review of 189 consecutive patients. Nig Q J Hosp Med. 2010;20(1): 38-41. DOI: 10.4314/NQJHM.V20I1.58015
- Sahabi S, Abdullahi K. Histopathological review of male breast cancer in Sokoto, Nigeria. undefined. Published online; 2017. DOI: 10.4103/ATP.ATP 11 17
- Mandong B, Emmanuel I, Vandi K, Yakubu D. Triple negative breast cancer at the Jos University Teaching Hospital. Annals of Tropical Pathology. 2017;8(1):20. DOI: 10.4103/ATP.ATP_14_17
- Usman A, Iliyasu Y, Atanda A. Molecular subtyping of carcinoma of the female breast in a tertiary teaching hospital in Northern Nigeria. Annals of Tropical Pathology. 2019;10(1):20. DOI: 10.4103/ATP.ATP_51_18
- Bewtra C. Clinicopathologic features of female breast cancer in Kumasi, Ghana. Int J Cancer Res. 2010;6(3):154-160.
 DOI: 10.3923/IJCR.2010.154.160
- Ebughe GA, Ugbem TI, Ushie DE, Effewongbe S, Udosen JE, Umoh MS. Prevalence of benign breast lesions, epithelial proliferations with or without atypia in calabar-a retrospective review. Int J Trop Dis Health. 2019;8:1-7. DOI: 10.9734/IJTDH/2019/V37I130157
- An audit of 149 consecutive breast biopsies in Ibadan, Nigeria.
 Available:https://pjms.com.pk/issues/aprjun 108/article/article14.html
 Accessed November 23, 2022

- 22. Gogo-Abite M, Nwosu SO. Histopathological characteristics of female breast carcinomas seen at the University of Port Harcourt Teaching Hospital, Port Harcourt Nigeria. Niger J Med. 2005;14(1): 72-76.
 - DOI: 10.4314/NJM.V14I1.37139
- 23. Jedy-Agba E, Curado MP, Ogunbiyi O, et al. Cancer incidence in Nigeria: A report from population-based cancer registries. Cancer Epidemiol. 2012;36(5):271-278. DOI: 10.1016/J.CANEP.2012.04.007
- Adesunkanmi ARK, Lawal OO, Adelusola KA, Durosimi MA. The severity, outcome and challenges of breast cancer in Nigeria. Breast. 2006;15(3):399-409.
 DOI: 10.1016/J.BREAST.2005.06.008
- 25. Afolayan E, Ibrahim O, Ayilara G. Cancer patterns in Ilorin: An analysis of ilorin cancer registry statistics. Tropical Journal of Health Sciences. 2012;19(1). DOI: 10.4314/tjhc.v19i1
- Parsa N. Environmental factors inducing human cancers. Iran J Public Health. 2012; 41(11):1.
 Access on November 25, 2022.
- 27. Henson DE, Chu KC, Levine PH. Histologic grade, stage, and survival in breast carcinoma: Comparison of African American and Caucasian women. Cancer. 2003;98(5):908-917. DOI: 10.1002/CNCR.11558
- 28. Ibrahim IM, Iliyasu Y, Mohammed AZ. Histopathological review of breast tumors in Kano, Northern Nigeria. Sub-Saharan African Journal of Medicine. 2022;2(1):47. DOI: 10.4103/2384-5147.150471.

© 2022 Ayo-Aderibigbe et al.; This is an Open Access article distributed under the terms of the Creative Commons Attribution License (http://creativecommons.org/licenses/by/4.0), which permits unrestricted use, distribution, and reproduction in any medium, provided the original work is properly cited.

Peer-review history:

The peer review history for this paper can be accessed here: https://www.sdiarticle5.com/review-history/94708