

Archives of Current Research International

20(8): 1-9, 2020; Article no.ACRI.63038 ISSN: 2454-7077

Led Light in Epidermis Hyperpigmentation

Ana Karoline Campos Araújo^{1*}, Nicole Krystie Barbosa Naves¹, Florence Germaine Tible Lainscek², Sávia Denise Silva Carlotto Herrera², Livia Gomes de Oliveira¹, Taynara Dantas Batista¹, Paula Leylane Tavares Brito¹, Wellington Carlos da Silva¹, Elaine Mayra Teixeira Pereira³, Joaquim Celito Lopes Batista⁴ and Tayla Querido Santos Disconzi⁵

¹Academic of the Physiotherapy Course, UnirG University, Av. Rio de Janeiro, N° 1585 - St. Central, Gurupi - TO, 77403-090, Brazil.
²Departmentof Health Sciences, The Federal University of Tocantins (UFT), Gurupi/TO, Brazil. Gurupi University (UNIRG), Gurupi/TO, Brazil.
³Aesthetic Nursing, Faculdade Batista, MG, Gurupi UnirG University, Gurupi - TO, Brazil.
⁴Public Health Management, Collective and Family by FACIMAB - PA, Brazil.
⁵Dermato-Functional Physiotherapy, The University of Gurupi UNIRG, Gurupi/TO, Brazil.

Authors' contributions

This work was carried out in collaboration among all authors. Authors AKCA, NKBN, FGTL and SDSCH designed the study, performed the statistical analysis, wrote the protocol, and wrote the first draft of the manuscript. Authors LGO, TDB, PLTB and WCS managed the analyses of the study. Authors EMTP, JCLB and TQSD managed the literature searches. All authors read and approved the final manuscript.

Article Information

DOI: 10.9734/ACRI/2020/v20i830214 <u>Editor(s):</u> (1) Ass. Prof. M. A. Elbagermi, Misurata University, Libya. <u>Reviewers:</u> (1) Tariq Namad, UC Health Ohio, USA. (2) Ilea Mihail-Ovidiu, 'Gr.T.Popa' University of Medicine and Pharmacy, Romania. Complete Peer review History: <u>http://www.sdiarticle4.com/review-history/63038</u>

Original Research Article

Received 19 September 2020 Accepted 23 November 2020 Published 12 December 2020

ABSTRACT

Aging is a natural process that causes several changes in the body, especially the skin with the loss of tonicity and brightness, which makes frequent the search for longevity in society, and over time, dissatisfaction with the external image of the body worsens, so health care and skin have become a primary factor for self-esteem, social relations and quality of life. LED is a phototherapy feature that has been used for the treatment of skin hyperpigmentation. This research aims within

*Corresponding author: Email: warlynevesaraujo@gmail.com;

this spectrum to analyze the results of the effect of LED light on hyperpigmentation in the epidermis. Systematic literature review through bibliographic research in the electronic databases of the Virtual Health Library - VHL: Latin American and Caribbean Literature on Health Sciences (LILACS); Scientific Electronic Library Online (Scielo), Pubmed-NCBI and Google Scholar, using the descriptors: hyperpigmentation, LED light, bleaching, epidermis, rejuvenation, and aesthetics. We analyzed 5 original articles that present similar objectives among themselves, seeking to understand the use of LED in the bleaching of hyperpigmentation of the epidermis and its other beneficial effects on the skin. Because of the studies, it can be concluded that LED light is an effective option not only in the bleaching of epidermis hyperpigmentation but also in other aspects such as hydration, rejuvenation, viço, and skin quality.

Keywords: LED light; whitening; epidermis; rejuvenation; hyperpigmentation; aesthetics.

1. INTRODUCTION

The search for longevity has become something frequent in society, and over time, dissatisfaction with the external image of the body is aggravated, so health and skincare have become a primary factor, especially for self-esteem, social relationships, and quality of life [1].

The skin acts functionally as a protective wrap to the external environment and is considered the largest organ of the human body, acts controlling the loss of body fluids, avoiding the penetration of foreign and harmful substances to the body, functioning as a protective cover and a barrier impervious to many substances, and is divided into three layers with distinct functions: Epidermis being the most superficial layer (external) and the main barrier of defense, dermis being the intermediate layer with vascularized tissue and hypodermic (deeper) consisting of fatty tissue [2].

Aging is a natural process that causes several changes in the body, especially the skin with the loss of tonicity and shine, forming folds, becoming flaccid, wrinkled, and hyperpigmented, and still suffers a reduction in the production of important components such as collagen and elastin [1].

Among the alterations presented by the aging process or response to aggressoragents hyperpigmentation is characterized by an increase in the number of melanocytes, and by the excessive production of melanin in the melanosomes, present in the dermis or epidermis. They are unaesthetic and may arise due to several factors, including aging and hormonal changes, such as the climacteric and menopause period [3].

Studies indicate a higher incidence of hyperpigmentation in individuals with darker hair,

eyes, and skin, being more frequent in women than in men, is rare in childhood and lightskinned individuals, and also observe that it does not occur in the infant, showing to be more frequent in adults/young [4].

Pigmentary dyschromia is characterized by changes in skin tone, where lighter spots are called hypochromic and are caused by decreased epidermal melanin, and darker spots are hyperchromic that are produced by excess melanin production and may also be related to the lack of vitamin B, producing mostly an unaesthetic result [2].

For hyperpigmentation, there must be a stimulus in melanocytes, and this stimulation is due to internal or external factors that lead to excessive production of dermal or epidermal melanin and originates hyperchromic, which are called chloasma or melasma, ephelides or arda, lentigos, and post-inflammatory hyperchromic. These contribute to a constant increase in the demand for treatments aimed at delaying the chronological effects of aging [1].

In this sense, there are several non-invasive techniques in the area of Dermatofunctional Physiotherapy used for the treatment of both facial and body hyperchromic, one of them is the light emitter diode (LED), because it is painless and safe phototherapy, without side effects and recovery time, has become a promising and effective way to treat hyperchromic [3].

Phototherapy is a resource used to stimulate neocollagengenesis, analgesic, antiinflammatory, healing, biomodulator, the activator of cellular metabolism, which increases the permeation of water and dermo-cosmetic nutrients, fights free radicals, has a bactericidal effect, lightens stains, restores skin integrity, moisturizes and moisturizes the face, being indicated for aesthetic treatments [5]. The energy resulting from the light of the LEDs, act directly on the cells, that is, on the permeability of the cell membrane, in their organelles that are the mitochondria, and in their physiological processes such as the synthesis of ATP [6].

The physiological effects happen by increasing metabolism and the cells that interact in our body with the emission of light, causing a photostimulation or photoinhibition response, crucial to scar processes, and acceleration of the inflammatory process [3]. The use of coherent lights stands out as a bio stimulating method for tissue repair that increases cell proliferation and collagen synthesis. For the stimulation of physiological effects, therapeutic laser diodes are used: red, with a wavelength of 660nm, infrared, with 808 nm, blue LED with a wavelength range around \pm 470nm and amber LED with a wavelength around \pm 590 nm [5].

In humans, there are chromophores in the skin that are photos dynamically active and photoenterable substances [7]. Chromophores are natural and external pigments, which encompass a group of atoms that gives color to a substance and absorbs light with a specific wavelength in the visible spectrum [8]. Currently, numerous chromophores are known for various phototherapeutic modalities, such as melanin, water, exogenous pigments, and photosensitizing drugs (psoralens and PDT photosensitizers) [7].

Evidence shows positive effects in the treatment of rejuvenation and repair of damage with blue LED light, as it is one of the most used phototherapies, has the bactericidal function, at the site of the application occurs an important reaction of stimulation of water molecules, thus causing the breakage of cell bridges that cause the stains promoting whitening effect, in addition to deep hydration of the skin [5].

With everything, few explanations specifically address the LED in the hyperpigmentation of the epidermis, even though its great benefits in skin whitening are evidenced. Thus, this research aims within this spectrum to analyze the results of the effect of LED light on hyperpigmentation in the epidermis.

2. MATERIALS AND METHODS

This study is characterized as a systematic literature review through bibliographic research conducted from August to September 2020, in open access publications available in Portuguese, Spanish, and English, in the electronic databases of the Virtual Health Library - VHL: Latin American and Caribbean Literature Health Sciences (LILACS); Scientific in Electronic Library Online (Scielo), Pubmed-NCBI and Google Scholar, to analyze the results of the effect of blue LED light on epidermis hyperpigmentation, using the following hyperpigmentation, LED descriptors: light, bleaching, epidermis, rejuvenation, and aesthetics.

The articles were selected according to the following inclusion criteria: articles up to 06 years of publication, original articles; be written in English, Spanish, or Portuguese and be related to descriptors. Publications that did not include the inclusion criteria were excluded.

Initially, 45,426 publications were selected, using the descriptors individually, the combination of the descriptors was subsequently used, following this combination method: Hyperpigmentation and bleaching - 11 publications, LED light and whitening - 89 publications, rejuvenation and hyperpigmentation - 23 publications, epidermis and bleaching - 13 publications, aesthetics and bleaching - 485 publications, rejuvenation and LED light - 13 publications, epidermis and LED light - 32 publications, aesthetics and LED light -31 publications, totaling 701 articles, were excluded in this stage 44,725. Subsequently, the following filters were used: Full text, year, and obtained language. lt was then for and hyperpigmentation bleaching 0 publications, LED light and whitening - 25 publications, rejuvenation and hyperpigmentation - 11 publications, epidermis and whitening - 2 publications, aesthetics and whitening - 92 publications, rejuvenation and LED light - 3 publications, epidermis and LED light - 7 publications, aesthetics and LED light - 5 publications, of these, again filtering was used totaling 145 articles that were included after reading the abstract. After reading, articles that did not meet the inclusion criteria were excluded, obtaining at the end 05 articles that contemplate the proposal of the revision.

3. RESULTS

We analyzed 5 original articles that present similar objectives among themselves, seeking to understand the use of LED in the bleaching of hyperpigmentation of the epidermis, and its other beneficial effects on the skin, distributed in Fig. 1.

The main Autor	Year	Publication	Objective	Main Results
Culura et al	2014	View. Scientific of Unisalisian	Evaluate and describe the isolated and combined effects of treatment by means of phototherapy and electrolifting in static wrinkles.	There was no significant result using phototherapy and electrolifting in static wrinkles however, there were positive effects on epidermis bleaching.
Alves et al	2016	ASCES UNITA Repository	Analyze the efficacy of pharmacological actives and intervention with light-emitting diodes (LED) in the treatment of periorbital hyperpigmentation.	It was observed that group I that underwent acid therapy presented better results when analyzed about the width and area of extension of periorbital hyperpigmentation. While group II, which was subjected to the use of LEDs, showed better results regarding the width of periorbital hyperpigmentation.
Santos	2016	UNISC Institutional Repository	Evaluate in vivo the efficacy of the use of blue LED associated with the peeling of pyruvic acid and lactic acid in the cabin.	Improvement in skin appearance, greater homogeneity, and whitening of spots was observed through photographic evaluation, where a significant improvement can be observed (p< 0.05).
Rodrigues et al	2017	View. Scientific of Unisalisian	Compare the effects of phototherapy using blue LED and zinc and selenium trace elements in the treatment of facial melasma when associated and individualized.	The hypothesis that the association of blue LED with trace elements showed higher results in facial melasma compared to individualized resources was not proven.
Ferreira et al The main Autor	2017	View. Scientific of Unisalisian	Verify the efficacy of Phototherapy associated with Orthomolecular Therapy in the treatment of Periorbital Hyperpigmentation, and evaluate the results of individualized treatment and or when associated.	There was no result in the study in which it was hypothesized that the association of techniques with procedures performed individually showed better results in the bleaching of periorbital hyperpigmentation.

,Table 1. Analysis of publications

Araújo et al.; ACRI, 20(8): 1-9, 2020; Article no.ACRI.63038

Author	Division of groups	Frequency of sessions	Protocol
CULURA et al., 2014	Three groups: LED phototherapy group(G1), Electrolifting Group(G2), Combined therapy group phototherapy and electrolifting (G3).	10 sessions, 2 weekly sessions.	G1 was exposed to red LED light for 7 minutes. G2 used micro galvanic current for 20 minutes (standardized time). G3 micro galvanic current for 20 minutes Then was exposed to the red LED light for 7 minutes.
ALVES et al, 2016	Group 1 cosmetic with the active ingredients, Group 2 was applied the blue LED, Group 3, the cosmetic was applied with the active ingredients associated with the intervention with blue LED.	10 sessions, 2 weekly sessions.	G1 cosmetic was applied with the active ingredients: thioglycolic acid 2%, tranexamic acid 5%, desonide 0.1%, on a gel basis. G2 blue LED was applied twice a week, G3 cosmetic was applied with the active ingredients: thioglycolic acid 2%, tranexamic acid 5%, desonide 0.1%; being used once a day in the night shift for 30 days, associated with intervention with blue LED.
SANTOS, 2016	Only one group of 3 volunteers who received chemical peeling applications associated with LED in the cabin for the treatment of melasma.	4 sessions fortnightly.	The skin was sanitized, and then the blue LED device (Hygialux, KLD) was positioned and for 10 minutes it was irradiated across the face with the patient, after the application of acids starting with pyruvic acid at 50%, waiting 10 minutes and removing with water. Then, the lactic acid peeling was applied to 92%, with removal after 10 minutes and the irradiation of the blue LED for another 5 minutes.
RODRIGUES et al. 2017	15 volunteers, Blue LED Group, Oligoelements Group, and Blue LED Group and Trace elements.	3 weekly sessions.	Blue LED Group: face hygiene, exfoliation, spot application of blue LED for 1 minute with a dose of 8 joules, toning. Oligoelements Group: face hygiene, exfoliation, application of zinc and selenium trace elements, toning. Blue LED group and trace elements: face hygiene, exfoliation, spot application of blue LED for 1 minute with a dose of 8 joules, application of zinc and selenium trace elements, toning, all groups finished with sunscreen SPF 30.
FERREIRA et al., 2017	Phototherapy and Orthomolecular Therapy Group, Phototherapy Group, Orthomolecular Therapy Group.	2 weekly sessions for the three groups, totaling 15 sessions.	Phototherapy group and Orthomolecular Therapy: Hygiene; Physical abrasion; Application of the blue LED for 1 minute with a dose of 8 Joules; Application of infrared LASER to 2 joules; Toning; Trace elements (Zinc and Iron); Sun protection. b) Phototherapy group: Hygiene; Physical abrasion; Blue LED for 1 minute with a dose of 8 joules; 2 joules infrared LASER; Toning; Sun protection. Orthomolecular therapy group: Hygiene; Physical abrasion; Toning; trace elements (Zinc and Iron)

Table 2. Comparison of samples

Araújo et al.; ACRI, 20(8): 1-9, 2020; Article no.ACRI.63038

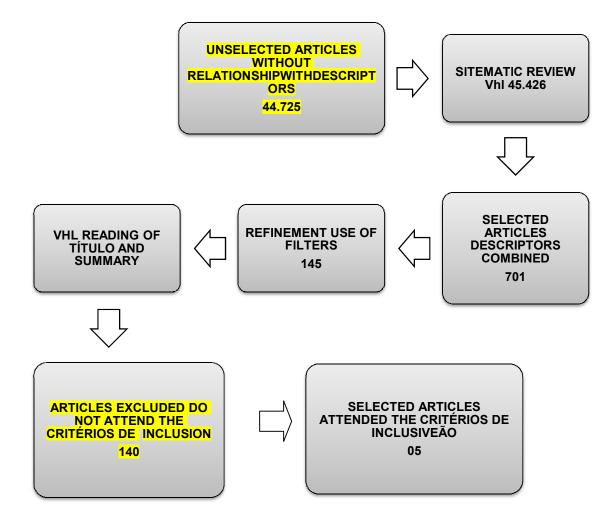

Fig. 1. Flowchart

The sample of the protocols of each study was compared individually, for better clarity of the results, using the division of the groups the frequency of sessions and the protocols of care performed as shown in chart 2.

4. DISCUSSION

Among the 05 articles selected, it is observed that there is a consensus regarding the positive effects of LED light on the hyperpigmentation of the epidermis, most of the other articles showed improvement only in other aspects such as hydration, viço, skin quality, rejuvenation, but did not obtain significant results about the improvement of hyperpigmentation.

According to the study [9] found the isolated and combined effects of techniques with LEDtherapy and electrolifting in static wrinkles, where nine female volunteers aged 45 to 55 years and randomized into three groups, Phototherapy Group (GF), Electrolifting Group (EG) and Combined Therapy Group (GTC) participated and evaluated by means of anamnesis, in addition to visual, tactile evaluation and photographic record before and after treatment.

Subsequently, ten sessions were held for each group with a frequency of two weekly sessions and three-day intervals between one and the other. It was observed that in none of the techniques there was a significant improvement in wrinkles, on the other hand, there were changes in hydration and tissue bleaching in the phototherapy and combination therapy groups. It was concluded that there was no significant result using phototherapy and electrolifting in static wrinkles however, there were positive effects on epidermis bleaching.

In the study by Alves et al. [10]. The efficacy of pharmacological actives in intervention with lightemitting diodes (LED) in the treatment of periorbital hyperpigmentation was analyzed. Three groups of women with periorbital hyperpigmentation were selected for the study. In the results referring to the area of extension of periorbital hyperpigmentation, before and after the proposed treatment in each group, it was verified that there was a statistically significant difference in all groups; emphasizing that group 02, which was the group submitted to association with the LED obtained a reduction in the extension of ±6,9cm² passing to ±2,2cm² already the length before treatment was ±1,8 cm passing to ±1 cm and the width was ±3,9 cm from ±2,5 cm after treatment. After a comparative analysis, it was observed that group I that underwent acid therapy presented better results when analyzed about the width and area of extension of periorbital hyperpigmentation. While group II, which was subjected to the use of LEDs, showed better results regarding the width of periorbital hyperpigmentation.

During the study by Santos [11] The efficacy of the use of blue LED associated with pyruvic acid and lactic acid peelings for cabin melasma treatment, with fortnightly applications for eight weeks, 03 volunteers who received the cabin protocol with the application sequence of the blue LED, 50% pyruvic acid, application of lactic acid 92% were chosen, ending with the application of blue LED again and application of the solar filter.

In the results obtained in the study by Santos [11], through photographic records and MASI index, as well as the evaluation of the quality of life of patients with the MelasQol questionnaire, it was observed the improvement in the skin aspect, greater homogeneity, and whitening of the spots through photographic evaluation, where a significant improvement can be observed (p< 0,05) only in one of the volunteers in the evaluation by the MASI proving the decrease in the severity of melasma. This study also points out that the association of blue LED with acid peels did not present adverse effects,

showing that this association makes the treatment very tolerable.

Other studies such as Rodrigues et al. [12] and Ferreira et al. [13] indicate that there was no efficacy in the treatment of epidermis bleaching using LED light associated with other techniques.

The study by Rodrigues et al. [12] consisted of comparing the effect of phototherapy using blue LED and zinc and selenium trace elements in the treatment of facial melasma when associated and individualized, the proposed treatment aimed provide bleaching and improve the to appearance of melasma. It was expected that the association of phototherapy by means of blue LED with zinc and selenium trace elements in the treatment of facial melasma would be more effective when compared to the use of individualized resources since phototherapy promotes the bleaching effect and antioxidant trace elements reduce the action of free radicals that are related to facial melasma. However, at the end of the treatment, the hypothesis that the association of blue LED with trace elements would present higher results in facial melasma was not proven compared to individualized resources.

And in the study by Ferreira et al. [13] the objective was to verify the effects of blue LED and infrared laser associated with zinc and iron trace elements on the bleaching of periorbital hyperpigmentation. Fifteen female volunteers with phototypes I and II were selected, thirteen sessions were performed with a frequency of two weekly sessions. It was concluded that there was no result in the study in which it was hypothesized that the association of techniques with the procedures performed individually denote better results in the bleaching of periorbital hyperpigmentation.

5. CONCLUSION

Given the studies, it can be concluded that LED light is an effective option not only in the bleaching of epidermis hyperpigmentation but also in other aspects such as hydration, rejuvenation, viço, and skin quality.

It is not pointed out that few publications address the effects of LED light on the hyperpigmentation of the epidermis and there is a need for more exploratory studies to be conducted to elucidate more about this subject.

DISCLAIMER

The products used for this research are commonly and predominantly use products in our area of research and country. There is absolutely no conflict of interest between the authors and producers of the products because we do not intend to use these products as an avenue for any litigation but for the advancement of knowledge. Also, the research was not funded by the producing company rather it was funded by personal efforts of the authors.

COMPETING INTERESTS

Authors have declared that no competing interests exist.

REFERENCES

 Silva EC. Terapia_com_diodo_emissor_ de_luz_LEDterapia_no_rejuvenescimento. INSTITUTE OF HIGHER EDUCATION -FASERRA. Final Course Work. Manaus; 2016. Available:https://portalbiocursos.com.br/oh

Available:https://portaibiocursos.com.br/on s/data/docs/229/162-

Terapia_com_diodo_emissor_de_luz_LED terapia_no_rejuvenescimento.pdf

 Araujo IL, Mejia DPM. Chemical peeling in the treatment of hyperchromias. 2014;13. Available:https://portalbiocursos.com.br/oh s/data/docs/18/87_-

_Peeling_quYmico_no_tratamento_das_hi percromias.pdf

 Estefano B. Treatments performed at a school clinic: The use of mandelic acid and depigmentation Hexylresorcionol in association or not with LED in the aesthetic treatment of hyperchromias; 2018.

> Available:https://scholar.google.com.br/ scholar? hl = en-GB & as_sdt = 0% 2C5 & q = article + on + blue + led + on + skin + whitening & btnG = # d = gs_qabs & u =% 23p% 3DAXWVInRzwRYJ

Cymbalist NC. Idiopathic cutaneous 4. hyperchromia of the orbital region: histopathological Clinical. and immunohistochemistry evaluation before and after treatment with high-energy pulsed light. Sao Paulo; 2004. Available:https://tese.usp.br/tese/disponive

Available:https://tese.usp.br/tese/disponive is/5/5133/tde-04042007-130543/pt-br.php

5. Vieira PF. Radiofrequency x LED in vascular suborbital depigmentation: A

literature review. University of Southern Santa Catarina – UNISUL; 2018. Available:https://riuni.unisul.br/handle/1234 5/5453 Accessed on: 18 May, 2020

 Yamada FR. The use of LED for the treatment of acne. The use of LEDs in the treatment of acne. Surg Cosmet Dermatol SP; 2017. Available:http://www.surgicalcosmetic.org.

br/detalhe-artigo/603/O-uso-do-LED-parao-tratamento-da-acne

- Paschoal FM, et al. The action of light in the treatment of acne vulgaris. Surgical & Cosmetic Dermatology; 2010. Available:https://www.researchgate.net/pu blication/45146253_A_acao_da_luz_no_tr atamento_da_acne_vulgar
- Fourteen MG. Laser: Fundamentals and indications in dermatology. Medigraphic arteniza em linea; 2009. Available:https://www.medigraphic.com/pdf s/cutanea/mc-2009/mc091b.pdf
- 9. Culura BG, et al. Phototherapy and electrolifting in the treatment of static wrinkles phototherapy electrolifting and wrinkle treatment of static. Ver. Cientifica do unisalesiano-lins-SP; 2014. Available:http://www.salesianolins.br/unive rsitaria/artigos/no11/artigo75.pdf
- 10. Alves IRC, et al. Effectiveness of pharmacological assets and intervention with Light emitting diodes (LED) in the treatment of periorbital hyperpigmentation; 2016.

Available:http://repositorio.asces.edu.br/ha ndle/123456789/535?mode=full

- Santos A. Associated use of chemical peels and LED in the treatment of melasma: Evaluation of the results and impact on the volunteers' quality of life. Institutional repository UNISC; 2016. Available:https://repositorio.unisc.br/jspui/h andle/11624/1171
- 12. Rodrigues CMS, et al. Comparative study through the association of phototherapy using blue LED and the trace elements zinc and selenium in the treatment of facial melasma Comparative estudy by asociation of phototherapy using blue LED and the tace elements zinc and selenium for the treatment of facial melasma. Ver. Scientific of unisalesiano-lins-SP: 2017.

Available:http://unisalesiano.edu.br/anaisE ncise/edicoes/2017/oral/Estetica.pdf#page =7 13. Ferreira, et al. Comparative study using the blue LED and infrared laser associated with the zinc and iron trace elements in the treatment of periorbital hyperpigmentation Comparative study using the blue led and infrared laser associated with zinc ande iron elements in the treatment of periorbital hyperpigmentation. Ver. Científica do unisalesiano-lins-SP; 2017. Available:http://www.salesianolins.br >universitaria> articles >article124

© 2020 Araújo et al.; This is an Open Access article distributed under the terms of the Creative Commons Attribution License (http://creativecommons.org/licenses/by/4.0), which permits unrestricted use, distribution, and reproduction in any medium, provided the original work is properly cited.

Peer-review history: The peer review history for this paper can be accessed here: http://www.sdiarticle4.com/review-history/63038